

Neurology Picture Quiz

SLJoN

Compiled by A. T. Alibhoy

E-mail: atalibhoy@yahoo.co.uk

Case 1

What is the radiological sign and the most likely underlying diagnosis?



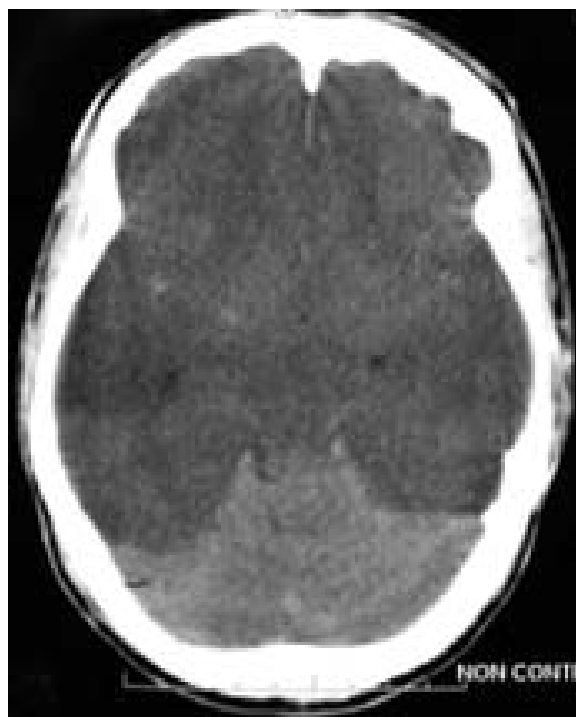

Case 2

What is the diagnosis and what associated congenital anomaly may be seen?



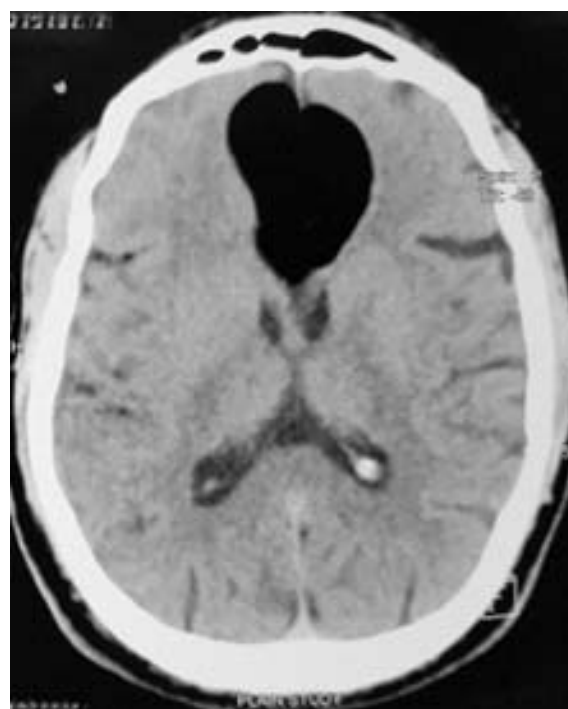

This is an open-access article distributed under the terms of the Creative Commons Attribution 4.0 International License, which permits unrestricted use, distribution, and reproduction in any medium, provided the original author and source are credited.

Case 3

What is the diagnosis and its clinical significance?

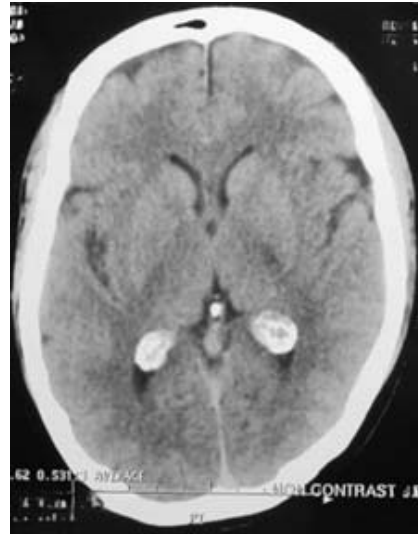

**Case 4**

What is the most likely diagnosis and what has resulted in the multiple fluid levels?

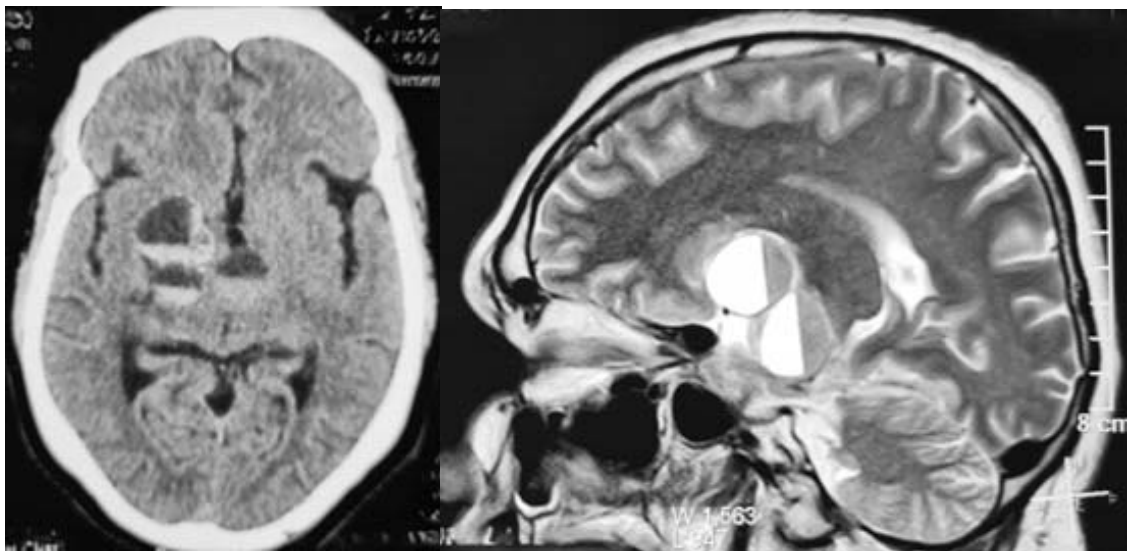

**Case 5**

What is the diagnosis and the underlying pathophysiological mechanism?

