

Axial image from contrast CT Abdomen

S R Siriwardena¹

¹ Department of Anatomy, Faculty of Medicine, University of Kelaniya



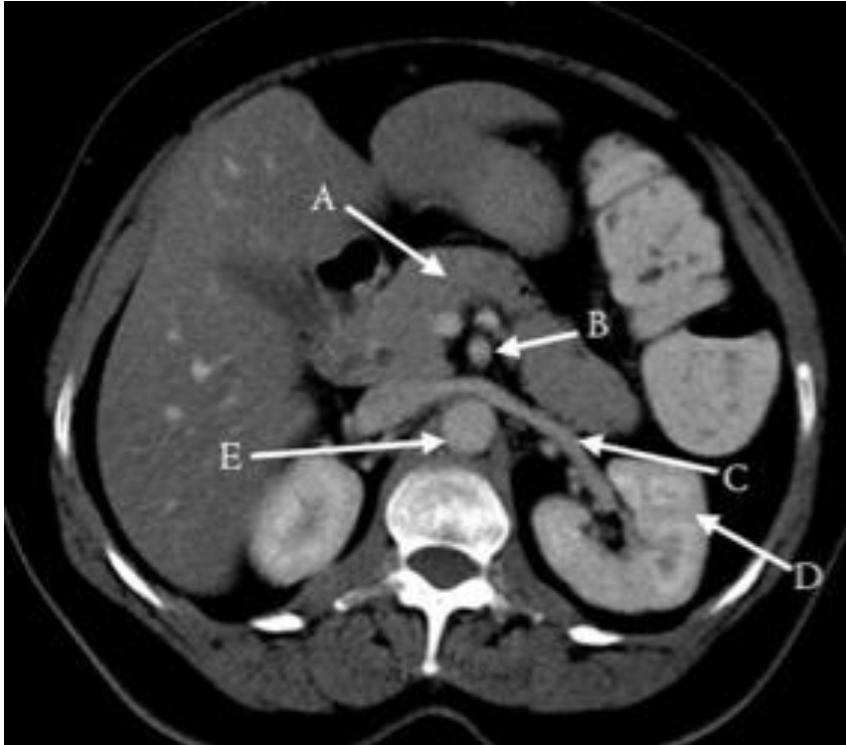

Answers

1. A. Body of the pancreas
B. Superior mesenteric artery
C. Left renal vein.
D. Left kidney.
E. Descending aorta.
2. First lumbar vertebral body level (L-1)
3. a. Superior mesenteric artery syndrome
b. Nutcracker syndrome

Axial image of contrast CT abdomen

1. Identify the structures A- E.
2. Name vertebral body level related to the structure “B”.
3. Name two clinical conditions related to the structure “B”.

DOI: <https://doi.org/10.4038/slaj.v8i1.236>

Sri Lanka Anatomy Journal 2024; 8(I): 113

Corresponding author

S R Siriwardena

E-mail: shrmsiriwardana@kln.ac.lk



<https://orcid.org/0000-0002-6865-4292>

SLAJ, 8(I) 2024

CC BY 4.0



This is an Open Access article distributed under the terms of the Creative Commons Attribution 4.0 license (unless stated otherwise) which permits unrestricted use, distribution and reproduction in any medium, provided the original work is properly cited. Copyright is retained by the author(s).